

## RAPORT MEDICAL

**Nume pacient:** BRANZA DUMITRU

**Varsta:** 55 ani

**Telefon:** 0742005084

**Nr. consult:** 108

**Data:** 13.03.2021 **Ora:** 15:03

**Data nasterii:** 27.08.1965 **CNP:** 1650827170313

**Motivele prezentarii:** polakiurie nocturna, senzatie de mictiune incompleta, incontinenta urinara, jet urinar cu presiune moderata

**Istoric:** AVC (iunie 2020)

Crize comitiale

Dz tip II nou diagnosticat

**Antecedente heredocolaterale:**

**Antecedente personale patologice:**

**Conditii de viata si munca:**

**Examen obiectiv :**

**Examine paraclinice:** EX ECOGRAFIC

RD- fara dilatatie, fara calculi

VU- partial destinsa, cu aspect de lupta

RS- fara dilatatie, fara calculi

**Diagnostic:** Vezica urinara hiperactiva

Suspiciune T.V.

**Recomandari:** Uretrocistoscopie

**Tratament:**

Vesomni 1cp/zi pt 30 de zile

**Dr. CALIN CRISTIAN**

**Specialitatea:** UROLOGIE

10755021771

**Semnatura si parafa**

Dr. CALIN CRISTIAN  
medic primar urolog  
competenta ecografie generala  
CNP C 37526

6C1

Renal

IR

Tx Power 100%

MI 1.00

TIS 0.6

TIB 0.6

ASC 1

DTCE High

Dyn R 55 dB

THI 3.6 MHz

6 dB

17 fps



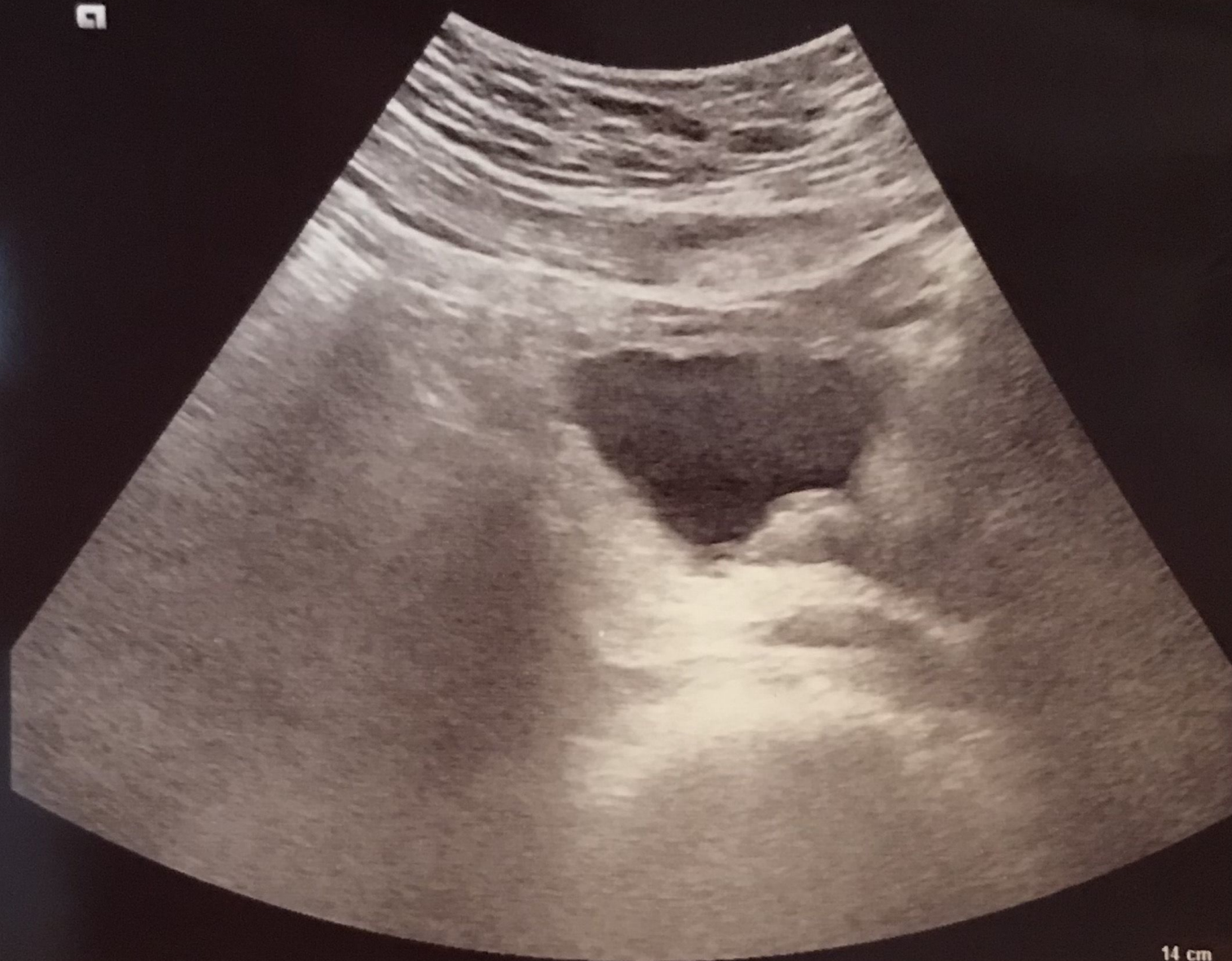

14 cm

# TRATAMENT ACTUAL

| MEDICAMENT             | Dimineață | Prânz | Seară |
|------------------------|-----------|-------|-------|
| Depakine (500 mg)      | 2         | 0     | 2     |
| Levetiracetam (500 mg) | 1/2       | 0     | 1/2   |
| Atacand (16 mg)        | 1         | 0     | 0     |
| Norvasc (10 mg)        | 0         | 0     | 1     |
| Tenaxum (1 mg)         | 0         | 1     | 0     |
| Metoprolol (25 mg)     | 1         | 0     | 1     |
| Aspenter (75 mg)       | 0         | 1     | 0     |
| Sortis                 | 0         | 0     | 1     |
| Lioresal (10 mg)       | 1         | 0     | 1     |
| Milurit (300 mg)       | 0         | 0     | 1     |
| Serlift (50 mg)        | 1         | 0     | 0     |
| GLUCOPHAGE (750mg)     | 0         | 1     | 1     |
| DIAPREL (60mg)         | 1/2       | 0     | 0     |
| VESOMNI (6mg/0,5mg)    | 0         | 0     | 1     |