

GRADINAR
U VICTOR
UM

Spital Județean Braila
Laborator UPU
Indiko
User Software 7.0.2
Date 23/09/2020
Time 23:17

Test	Result	Unit	Ref. ranges
ALT	108	U/l	0.0 - 45.0
AST	142	U/l	0.0 - 35.0
Crea Comp.	1.4	mg/dl	0.57 - 1.12
Urea	72.4	mg/dl	13.00 - 43.00
Gluc GP	116.1	mg/dl	74.00 - 105.00

Name: GRADINARU VICTOR UM
Time: 23-09-2020 22:51 ID: 11

SP. JUD. DE URG. BRAILA UFU

Dept.: Mode: Whole

Test	Result	Ref. range
Para	13.4 x 10 ⁹ /L	4.0 - 10.0
WBC	2.0 x 10 ⁹ /L	0.8 - 4.0
Lymph#	1.6 x 10 ⁹ /L	0.1 - 1.5
Neut#	9.8 x 10 ⁹ /L	2.0 - 7.0
Gran#	15.0 %	20.0 - 40.0
Lymph%	11.8 %	3.0 - 15.0
Mid%	73.2 %	50.0 - 70.0
Gran%	11.0 - 16.0	50.0 - 70.0
HGB	12.7 g/dL	11.0 - 16.0
RBC	4.16 x 10 ¹² /L	3.50 - 5.50
HCT	39.0 %	37.0 - 54.0

Gender:	Age:
Tester:	Result
	93.9 fL
	30.5 pg
	32.5 g/dL
	13.7 %
	52.9 fL
	332 x 10 ⁹ /L
	6.6 fL
	14.8
	0.219 %
	0.108 - 0.282



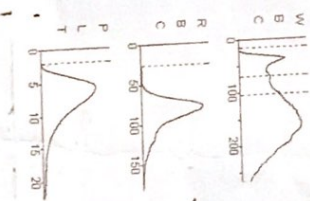

FISA RADIOLOGIE

GRADINARU GHEORGHE		M	75 ani
Act		Cod numerie personal 1450410090020	
Buletin de identitate BE 203425		Mediu RURAL	
Prenume mama		Tara ROMANIA	
Adresa		Localitate	
Str ALEEA METALURGISTILUI Nr 6 BI 18 Ap 100		Braila	
Sector \ Judet BRAILA		Loc de munca	
Telefon		Ocupatie pensionar	

Doza iradiere pacient			
DAP(μGy)	DLP(mGy)	MGD(mGy)	ESAK(mGy)
0.00	0.00	0.00	0.00

Venit din: GARDA		Departament: UPU	
Diagnostic trimitere Pneumopatie			
REZULTAT			
Hiluri accentuate. Cordul si aorta sunt normale. Cateva microcalcificari la baza hemitoracelui stang.			
CONCLUZII			
APARAT SWISSRAY			

Medic: Dr. COSMESCUI PETRE	
Proceduri	
Cod OMS	Denumire
T03501	RADIOGRAFIA TORACICA

ID: _____ Name: _____
Masculin Data master: _____
10 mm/mV 25 mm/s Filter: H50 D 150 Hz



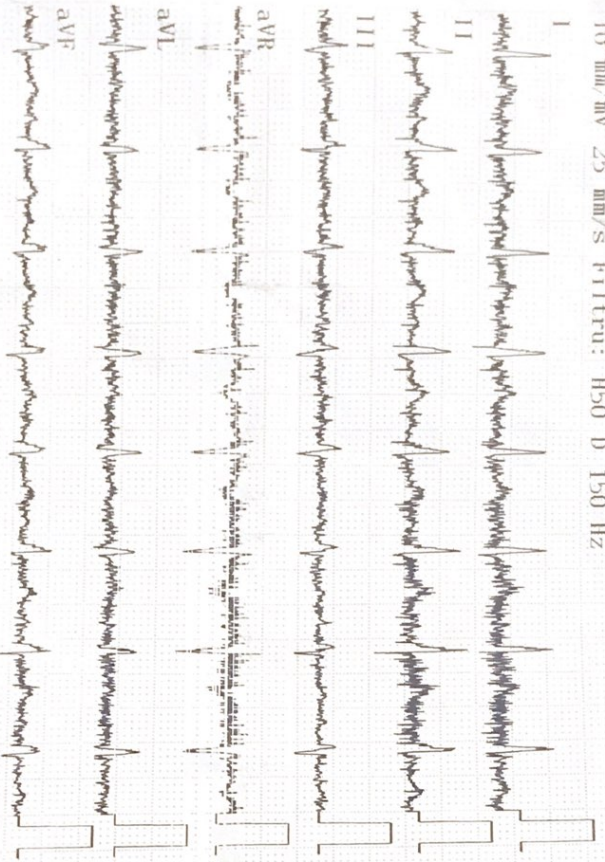

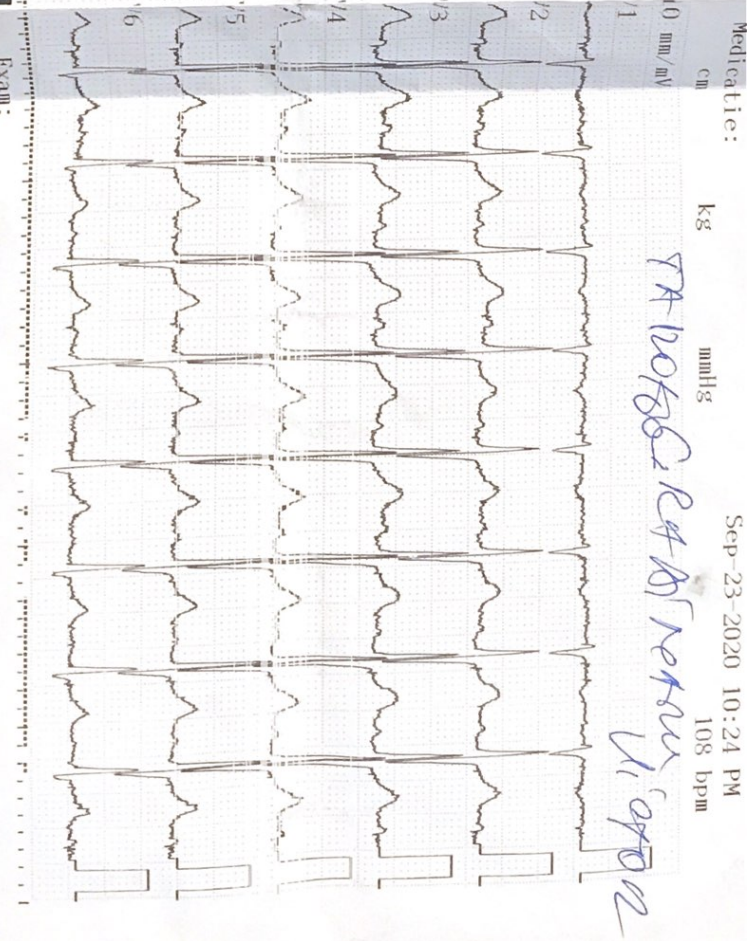

1250K 05-05 03-05P Sectie: _____

Exam: _____